

Development of a novel method for visualizing restricted diffusion using subtraction of apparent diffusion coefficient values

by Irfan 01

Submission date: 30-Apr-2020 04:54PM (UTC+0700)

Submission ID: 1311992611

File name: n_using_subtraction_of_apparent_diffusion_coefficient_values.pdf (395.68K)

Word count: 5048

Character count: 25967

Development of a novel method for visualizing restricted diffusion using subtraction of apparent diffusion coefficient values

YUUKI YOSHIMURA^{1,2}, MASAHIRO KURODA¹, IRFAN SUGIANTO^{3,4}, ABDULLAH KHASAWNEH³, BABATUNDE O. BAMGBOSE³, KENTARO HAMADA¹, MAJD BARHAM³, NOUHA TEKIKI³, AKIRA KUROSUMI⁵, TOSHI MATSUSHITA⁵, SEIICHIRO OHNO⁵, SUSUMU KANAZAWA⁶ and JUNICHI ASAUMI³

¹Department of Radiological Technology, Graduate School of Health Sciences, Okayama University, Okayama 7008558;

²Department of Radiology Diagnosis, Okayama Saiseikai General Hospital, Okayama 7008511; ³Department of Oral and Maxillofacial Radiology, Okayama University Graduate School of Medicine, Dentistry and Pharmaceutical Sciences, Okayama 7008558, Japan; ⁴Department of Oral Radiology, Faculty of Dentistry, Hasanuddin University,

Makassar 90245, Indonesia; ⁵Central Division of Radiology, Okayama University Hospital; ⁶Department of Radiology, Okayama University Graduate School of Medicine, Dentistry and Pharmaceutical Sciences, Okayama 7008558, Japan

Received February 15, 2019; Accepted July 2, 2019

DOI: 10.3892/mmr.2019.10523

Abstract. In order to visualize restricted diffusion, the present study developed a novel method called 'apparent diffusion coefficient (ADC) subtraction method (ASM)' and compared it with diffusion kurtosis imaging (DKI). The diffusion-weighted images of physiological saline, in addition to bio-phantoms of low cell density and the highest cell density were obtained using two sequences with different effective diffusion times. Then, the calculated ADC values were subtracted. The mean values and standard deviations (SD) of the ADC values of physiological saline, low cell density and the highest cell density phantoms were $2.95 \pm 0.08 \times 10^{-3}$, $1.90 \pm 0.35 \times 10^{-3}$ and $0.79 \pm 0.05 \times 10^{-3}$ mm²/sec, respectively. The mean kurtosis values and SD of DKI were 0.04 ± 0.01 , 0.44 ± 0.13 and 1.27 ± 0.03 , respectively. The ASM and SD values were $0.25 \pm 0.20 \times 10^4$, $0.51 \pm 0.41 \times 10^4$ and $4.80 \pm 4.51 \times 10^4$ (sec/mm²)², respectively. Using bio-phantoms, the present study demonstrated that DKI exhibits restricted diffusion in the extracellular space. Similarly, ASM may reflect the extent of restricted diffusion in the extracellular space.

Introduction

Diffusion weighted images (DWIs) have been reported useful for early diagnosis of tumors and cerebrovascular disorders

such as cerebral infarction in clinical practice for magnetic resonance imaging (MRI) (1-3). The apparent diffusion coefficient (ADC) map calculated from DWIs is also used clinically, reflecting both free and restricted diffusion. Free diffusion occurs in the absence of a physical barrier and represents the normal distribution of water molecules spreading during a certain time. Restricted diffusion occurs with barriers such as membranes and multiple compartments in living organisms (4).

Recent techniques such as diffusion kurtosis imaging (DKI) (5,6), which analyze the movement of water molecules in restricted diffusion, have been reported. DKI shows restricted diffusion as an index of kurtosis, indicating the degree of deviation from the normal distribution. Recent clinical research indicates that DKI is useful to diagnose acute stage cerebral infarction, glioma, Alzheimer's disease, Parkinson's disease, attention deficit hyperactivity disorder, multiple sclerosis, temporal lobe epilepsy, traumatic brain injury and spinal cord lesions (7-20). Among restricted diffusion imaging techniques, DKI has advantages such as high specificity for restricted diffusion; a small number of b-values, which results in a relatively short imaging time; and quantitative capability. However, it has disadvantages such as the difficulty to understand intuitively the value of the kurtosis, due to the lack of assumption of the biophysical model; the variation in the kurtosis depending on the range of the b-value; and the requirement for specialized software for DKI. For the above reasons, DKI has not been used in routine clinical practice.

The present study developed a novel method to visualize restricted diffusion differently from DKI. Two ADC values with different diffusion times were used, and the difference between them was calculated. This method was referred to as 'apparent diffusion coefficient (ADC) subtraction method (ASM)'. The purpose of the present study was to compare ASM and DKI in order to examine whether ASM can reveal restricted diffusion using a cell-containing bio-phantom that was developed by our group.

Correspondence to: Professor Masahiro Kuroda, Department of Radiological Technology, Graduate School of Health Sciences, Okayama University, 2-5-1 Shikata-cho, Okayama 7008558, Japan
E-mail: kurodamd@cc.okayama-u.ac.jp

Key words: magnetic resonance imaging, apparent diffusion coefficient, diffusion kurtosis imaging, subtraction, restricted diffusion, bio-phantom, cell

Materials and methods

Phantom container. A microcuvette (halbmikro 1.5 ml; Greiner Labortechnik Manufacturing Ltd., Greiner, Germany) was installed in a phantom container that had an outer diameter of 9.5 cm in length, 14 cm in width and 7 cm in height (21). The interior of the container was filled with physiological saline (0.9% NaCl).

Bio-phantom. As bio-phantom, Jurkat cells were used, which were purchased from Bio Resource Center (Tsukuba, Japan). For cell culture, 10% fetal bovine serum (Filtron Pty Ltd., Victoria, Australia) and 1% penicillin-streptomycin-neomycin (Gibco; Thermo Fisher Scientific, Inc., Waltham, MA, USA) were added to RPMI-1640 medium (pH 7.4; Gibco; Thermo Fisher Scientific, Inc.). The incubation was carried out at 37°C with 5% CO₂. The number of cells with a diameter >8 μm was counted with an electric cell counter (Coulter Electronics Ltd., Luton, UK) prior to bio-phantom preparation, since the diameter of the majority of Jurkat cells is >8 μm, with the mean diameter being 9.6 μm (22). The Jurkat cells were encapsulated into bio-phantoms as previously described (22). Briefly, upon measuring the cell number, the cell solution was concentrated to ~0.89 ml, placed in a micro-cuvette (halbmikro 1.5 ml; Greiner Labortechnik Manufacturing Ltd.) and centrifuged at 161 × g for 5 min. Next, the supernatant was removed and the cell density was adjusted to ~1.8 × 10⁸ cells/ml. Upon treatment, the cells were enclosed in gellan gum (P-8169; Sigma-Aldrich; Merck KGaA, Darmstadt, Germany). Two types of bio-phantom were prepared. One was a pellet-like high cell density phantom, and the other was a low cell density phantom fixed with gellan gum. Each bio-phantom was enclosed in a phantom container.

MRI device, image analysis software and statistical analysis software. A 3.0T MRI system (MAGNETOM Prisma VE11C; Siemens AG, Munich, Germany) was used, which had a 20-channel head/neck coil. The image analysis software used was Image J (National Institutes of Health, Bethesda, MD, USA) (23). The DKI image analysis software used was diffusional kurtosis estimator (DKE) version 2.6 (24). Statcel4, which is an add-in of Excel (Microsoft Corporation, Redmond, WA, USA) was used for statistical analysis.

Bio-phantom heating device. A phantom container was installed in a self-constructed bio-phantom heating device, which was formed of ethylene-vinyl acetate copolymer and was connected to a circulating thermostatic chamber (Thermo-Mate BF-41; Yamato Scientific Co., Ltd., Tokyo, Japan). The temperature of the bio-phantom was adjusted to ~37°C, similarly to human body temperature.

Temperature measurement during MRI. For real-time phantom temperature measurements, an optical fiber thermometer (Fluoroptic™ m3300, Luxtron Co., Santa Clara, CA, USA) was installed in the micro-cuvette during MRI.

Imaging conditions. Table 3 shows the imaging conditions of DKI and ASM. In DKI, single shot-echo planar imaging (SS-EPI) (25) was used in three sequences of DKI-1, DKI-2

and DKI-3. In ASM, two types of readout segmentation of long variable echo-trains (RESOLVE) (26) sequences were used, namely RESOLVE-basic and RESOLVE-modify. Two types of DWI were obtained for ASM by changing the number of b-values. For RESOLVE-basic, the b-values were set to 3 points: 0, 500 and 1,000 sec/mm². For RESOLVE-modify, the b-values were set to 4 points: 0, 500, 1,000 and 10,000 sec/mm² (Table I). Since the number of b-values was different, the δ [motion probing gradient (MPG) pulse duration] and Δ (MPG pulse spacing) of both sequences changed. In the formula used to calculate b-values (Equation 1), 'Δ-δ/3' is called the effective diffusion time and represents the time during which diffusion phenomena are observed.

$$b = \gamma^2 G^2 \delta^2 (\Delta - \delta / 3) \quad (\text{Equation 1})$$

In the above formula, γ is the gyromagnetic ratio of protons and G is the gradient magnetic field strength. The effective diffusion time of RESOLVE-basic and RESOLVE-modify were 39.3 and 46.0 msec, respectively. The extension of the effective diffusion time has an upper limit. The effective diffusion time of this modification sequence is elongated until this limit. Imaging of both DKI and ASM was performed 5 times for the high cell density phantom and 9 times for the low cell density phantom.

Image processing of DKI. DKI image analysis software (DKE version 2.6 is published on the website of the Medical University of South Carolina (<http://academicdepartments.musc.edu/cbi//dkl>)). The DWIs obtained by imaging of DKI-1, DKI-2 and DKI-3 were processed with DKE to prepare a mean kurtosis (MK) image (Equation 2), which is a mean in the spatial direction. By interpolated processing, the voxel size of the MK image becomes 1.0 × 1.0 × 1.0 mm.

$$S = S_0 \exp(-b \cdot \text{ADC} + b^2 \cdot \text{ADC}^2 \cdot \text{MK} / 6) \quad (\text{Equation 2})$$

In the above formula, S is signal intensity and S₀ is the signal intensity when the b-value is 0 sec/mm². The b-values used are shown in Table I.

Image processing of ASM. The ADC values (ADC_b and ADC_m) were calculated for RESOLVE-basic using the 3 b-values: 0, 500 and 1,000 sec/mm², and for RESOLVE-modify using the above 3 b-values from 0 to 1,000 without 10,000 sec/mm². The formula used to calculate ASM is shown in Equation 3. As the variation of ADC values increases when ADC values are high, the absolute difference between ADC values (ADC_b and ADC_m) is divided by ADC_b value three times in ASM to adjust the variation of ADC values.

$$\text{ASM} = |\text{ADC}_b - \text{ADC}_m| / (\text{ADC}_b)^3 \quad (\text{Equation 3})$$

Image evaluation. Regarding the MK image, the MK values were determined from three regions of interest (ROI) of 1 × 4 pixels in the cell part inside the bio-phantom, and from ROIs of the same size in 6 areas of the physiological saline portion inside the phantom container. With regard to ASM, the signal intensity was determined from four ROIs of 3 × 3 pixels selected in the cell part of the bio-phantom. For DWI, each

Table I. Imaging conditions of diffusion kurtosis imaging and ASM.

Parameters	ASM		DKI		
	RESOLVE-basic	RESOLVE-modify	DKI-1	DKI-2	DKI-3
TR (msec)	8,000	8,000	6,000	6,000	6,000
TE (msec)	86	106	75	75	75
ES (msec)	0.56	0.56	0.93	0.93	0.93
FOV (mm)	120	120	120	120	120
Matrix	224x224	224x224	82x82	82x82	82x82
BW (Hz/pixel)	399	399	1,220	1,220	1,220
Averages	2	2	1	1	9
Segments	7	7	1	1	1
Slice thickness (mm)	5	5	5	5	5
Slice number	1	1	5	5	5
Phase direction	AP	AP	AP	AP	AP
δ (msec)	5.6	15.6	13.8	13.8	-
Δ (msec)	41.2	51.2	33.5	33.5	-
Diffusion time (msec)	39.3	46.0	28.9	28.9	-
b-value (sec/mm ²)	0,500,1,000	0,500,1,000,10,000	0,500,1,000	0,500,1,000	0
Diffusion direction	3	3	30	30	-
Imaging time (min:sec)	13:28	19:06	6:24	6:24	1:12

ASM, apparent diffusion coefficient subtraction method; DKI, diffusion kurtosis imaging; RESOLVE, readout segmentation of long variable echo-trains; TR, repetition time; TE, echo time; ES, echo space; FOV, field of view; BW, band width; AP, antero-posterior; δ , motion probing gradient (MPG) pulse duration; Δ , MPG pulse spacing.

b-value was obtained from the imaging of RESOLVE-basic and RESOLVE-modify. The signal intensity was also determined from 8 same-sized ROIs located in the physiological saline portion of the phantom container. Each signal intensity value was logarithmically transformed. Then, the ADC value for each ROI was calculated from the inverse of the slope and the ASM value was calculated using Equation 3.

Regarding the ADC_b, MK and ASM values, a multiple comparison test using the Steel-Dwass method was performed at a significance level of 5% between saline, low cell density phantom and the highest cell density phantom.

The total number of ROIs used for the calculation of the ADC and ASM values were 112 for physiological saline, 36 for low cell density phantom and 20 for the highest cell density phantom. The values used for the calculation of MK values were 84 for normal saline, 27 for low cell density phantom and 15 for the highest cell density phantom.

Results

The mean temperature and SD inside the bio-phantom during imaging were $37.2 \pm 0.7^\circ\text{C}$. The cell densities of the low cell density phantom and the highest cell density phantom were 1.21×10^8 and 7.41×10^8 cells/ml, respectively. The mean ADC_b and SD values of physiological saline, low cell density phantom and the highest cell density phantom were $2.95 \pm 0.08 \times 10^{-3}$, $1.90 \pm 0.35 \times 10^{-3}$ and $0.79 \pm 0.05 \times 10^{-3}$ mm²/sec, respectively (Fig. 1). As the cell density increased, the ADC_b decreased. A significant difference was observed using the Steel-Dwass

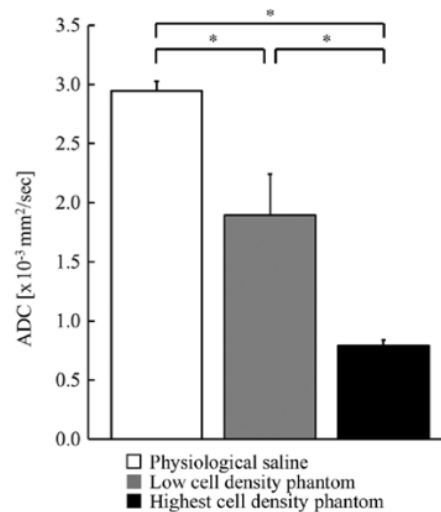

Figure 1. ADC values using RESOLVE-basic. White, gray and black columns indicate physiological saline, low cell density phantom and the highest cell density phantom, respectively. *P<0.05. RESOLVE, readout segmentation of long variable echo-trains. ADC, apparent diffusion coefficient.

method among the 3 groups. The mean MK and SD values of physiological saline, low cell density phantom and the highest cell density phantom were 0.04 ± 0.01 , 0.44 ± 0.13 and 1.27 ± 0.03 , respectively (Fig. 2). The mean ASM and SD values of

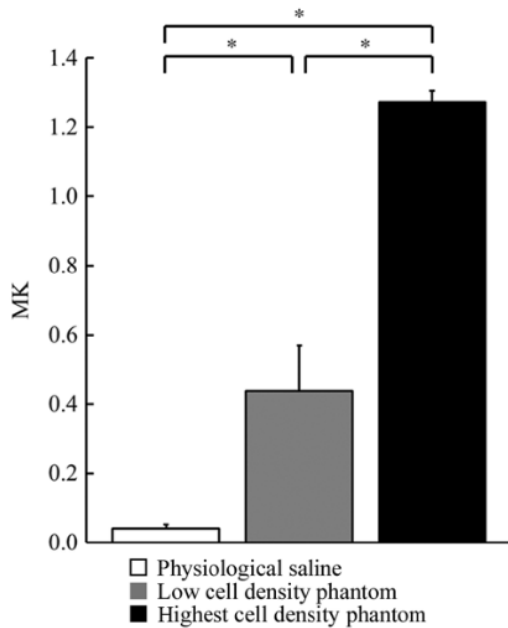

Figure 2. Mean kurtosis values. White, gray and black columns indicate physiological saline, low cell density phantom and the highest cell density phantom, respectively. * $P < 0.05$.

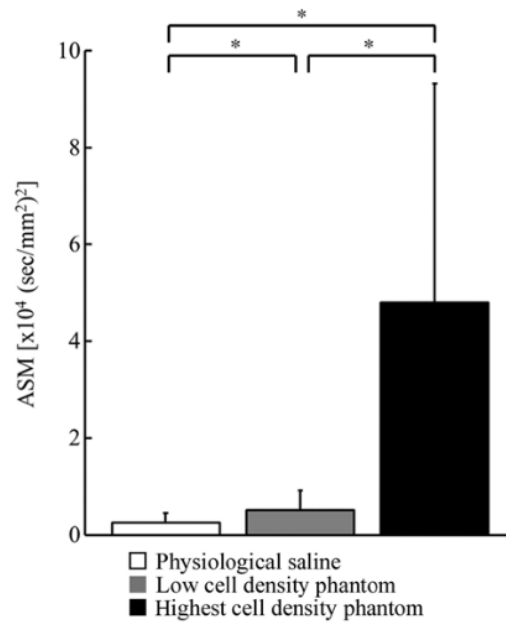

Figure 3. ASM values. White, gray and black columns indicate physiological saline, low cell density phantom and the highest cell density phantom, respectively. * $P < 0.05$. ASM, apparent diffusion coefficient subtraction method.

physiological saline, low cell density phantom and the highest cell density phantom were $0.25 \pm 0.20 \times 10^4$, $0.51 \pm 0.41 \times 10^4$ and $4.80 \pm 4.51 \times 10^4$ (sec/mm²)², respectively (Fig. 3). In contrast to the ADC_b, the MK₁₈ and ASM values increased as the cell density increased. Significant differences were observed among the 3 groups for both MK and ASM values.

Discussion

In the present study, a novel method named ASM was developed and its usefulness was demonstrated experimentally.

DWI is widely used clinically. There are two types of diffusion: Free and restricted, and both are represented by the ADC value. In recent years, imaging techniques such as DKI, which expresses restricted diffusion, have appeared and have been reported to be useful in the clinic. However, the method of imaging restricted diffusion is limited. In the present study, a novel method named ASM was developed and its usefulness was demonstrated experimentally. DKI is an imaging technique that quantitatively reveals how water molecules deviate from free diffusion. DKI has been reported to have more potential to evaluate the actual microstructure *in vivo* than an ADC map (5,6). Among restricted diffusion imaging techniques, DKI has advantages such as high specificity for restricted diffusion; a small number of b-values, which results in relatively short imaging time; and quantitative capability. Greater the b-values, the stronger the diffusion weighting, the higher the contrast in pathogenic tissues. In the present study, DKI, which is a diffusion analysis method of non-normal distributions, was considered the standard to evaluate restricted diffusion and was compared with ASM.

Numerous clinical studies using DKI have been reported. Hempel *et al* (27) observed a strong correlation between the grade of glioma and the MK value, stating that the higher the grade, the higher the MK value. Qi *et al* (28) also reported that the MK value increases as the grade of glioma and cell density increase. Wu *et al* (29) stated that the ADC value increases, while the MK value decreases, as a result of chemotherapy in cervical non-Hodgkin lymphoma. Wang *et al* (30) reported that the ADC value is low, while the MK value is high, in bladder tumors compared with bladder inflammation. Barrett *et al* (31) also stated that ADC values are low while MK values high in prostate cancer compared with normal prostate tissue. These results were similar to those of our study using bio-phantoms.

In the present study, the distance of the extracellular space was calculated by Kepler conjecture (32), with cell densities of the low cell density phantom and the highest cell density phantom of 1.21×10^8 and 7.41×10^8 cells/ml, respectively. The Kepler conjecture is a mathematical theorem about sphere packing in three-dimensional Euclidean space, which states that the maximum volume of closely-packed equally-sized spheres is ~74.05% of the total volume of the Euclidean space. The total volume of the spheres in 1 ml is 0.7405 ml, which is 74.05%. Assuming that the cell is a sphere, the volume of one sphere can be determined by dividing the total volume of the spheres by the cell density. The radius of the sphere is calculated from the volume of the sphere. Since the cells are not closely packed in 1 ml, the calculated radius of the sphere is larger than the actual cell radius. Doubling the calculated radius of the sphere indicates the distance between cell centers. The cell diameter minus this distance between cell centers is

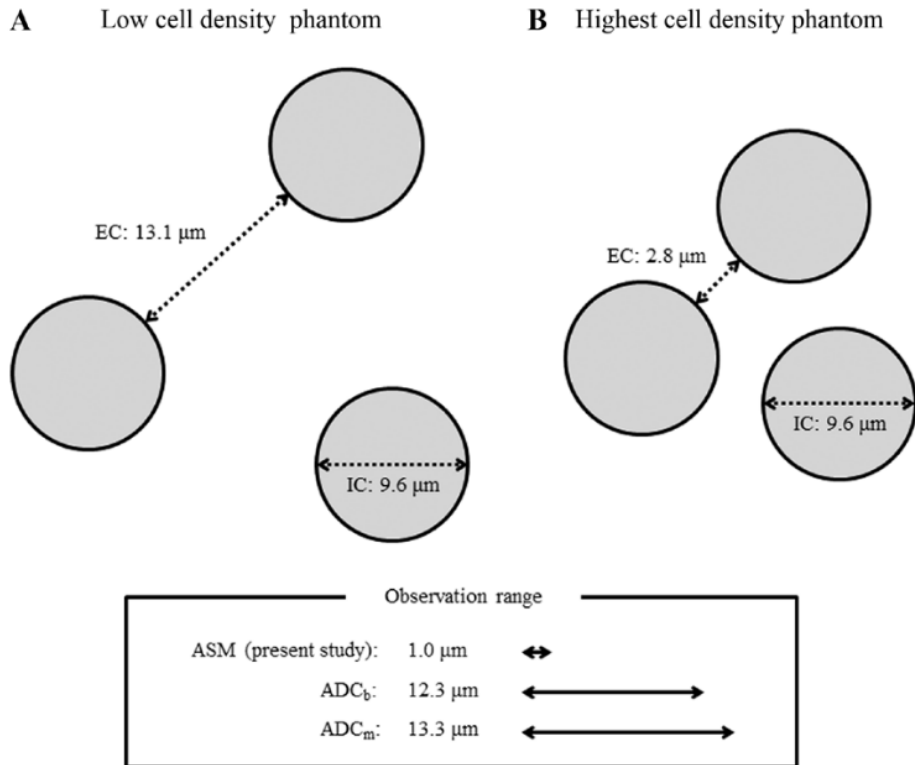

Figure 4. Correlation between the size of intracellular and extracellular spaces and the diffusion observation range using each method. (A) Low cell density phantom. (B) The highest cell density phantom. IC, intracellular space; EC, extracellular space; ADC_b, the apparent diffusion coefficient value using RESOLVE-basic; ADC_m, apparent diffusion coefficient value using RESOLVE-modify. RESOLVE, readout segmentation of long variable echo-trains.

defined as the distance between cell membranes (extracellular space) to evaluate the volume of the extracellular space. Since the cell diameter used in the present study is 9.6 μm (22), the distance of the extracellular space of the low cell density phantom is 13.1 μm, while that of the maximum cell density phantom is 2.8 μm (Fig. 4). The size of the intracellular space is the cell diameter, i.e. 9.6 μm.

The observation range of the diffusion phenomenon was calculated from the used effective diffusion time. This range changes according to the effective diffusion time. The subtraction of two ADC values via ASM, obtained using different diffusion times, may enable to observe diffusion phenomena in a narrow space. Although the ADC value itself may reflect both free and restricted diffusion, ASM may obtain information on restricted diffusion between cell membranes. The effective diffusion times of RESOLVE-basic and RESOLVE-modify are 39.3 and 46.0 msec, respectively. The Stokes-Einstein equation (33) indicates that water diffusion at 37°C is $3.0 \times 10^{-3} \text{ mm}^2/\text{sec}$. The range of water diffusion can be obtained by multiplying the ADC value of water, which is $3.0 \times 10^{-3} \text{ mm}^2/\text{sec}$ at 37°C, by the effective diffusion time. Then, the diameter of the range of water diffusion was calculated to be 12.3 and 13.3 μm for ADC_b using RESOLVE-basic and ADC_m using RESOLVE-modify, respectively. ASM may represent the difference between the two diameters, a range of 1.0 μm (Fig. 4).

In our results, the higher the cell density and the narrower the extracellular space, the lower was the ADC value, and conversely, both MK and ASM values increased. Conventionally, DKI is expected to be able to image restricted diffusion, and our data also support that DKI reflects restricted diffusion in extracellular space. Similarly, ASM may express the extent of restricted diffusion in the extracellular space.

In the present study, the imaging time of ASM (32.5 min in total) was longer than that of DKI (14 min in total). The image quality of DKI is lower than that of ASM. RESOLVE, used in ASM, is reported to improve image quality without distortion and make ADC values accurate (21). The reason for the length of the imaging time of current ASM is the high resolution and the high number of averages and segments to improve the image quality of ASM. If the image quality of ASM is set to be the same as that of DKI, the imaging time of ASM decreases to ~6 min, which is shorter than that of DKI. In the future, it is necessary to develop an ASM sequence for clinical research that shortens the imaging time while maintaining the image quality.

In ASM using RESOLVE-basic and RESOLVE-modify, the present study did not explore the effect of varying each effective diffusion time. If each effective diffusion time used in ASM differs, the degree of restricted diffusion may change. However, the 3.0T devices commonly used clinically have limitations in regard to changing the range of diffusion time remarkably.

In conclusion, using bio-phantoms, the present study clarified that DKI mainly reflects restricted diffusion in the extracellular space. Similarly, ASM may reflect the extent of restricted diffusion in the extracellular space. Future clinical studies are expected to demonstrate the potential of ASM as a useful tool for clinical imaging such as ADC maps.

Acknowledgements

Not applicable.

Funding

The present study was partially supported by Grants-in-Aid for Scientific Research (grant nos. C22591335, 15K09924 and 19K0809801) from the Ministry of Health, Labour and Welfare of Japan.

Availability of data and materials

The datasets used and/or analyzed during the current study are available from the corresponding author on reasonable request.

Authors' contributions

YY and MK conceived and designed the study, processed the data and wrote the article. YY, MK, IS, AK, BOB, KH, MB, NT, AK, TM, SO, SK and JA performed the experiments. IS, AK, KH, MB and NT edited the article. All authors read and approved the final version of the manuscript.

Ethics approval and consent to participate

Not applicable.

Patient consent for publication

Not applicable.

Competing interests

The authors declare that they have no competing interests.

References

- Bammer R, Keeling SL, Augustin M, Pruessmann KP, Wolf R, Stollberger R, Hartung HP and Fazekas F: Improved diffusion-weight single-shot echo-planar imaging (EPI) in stroke using sensitivity encoding (SENSE). *Magn Reson Med* 46: 548-554, 2001.
- Takahara T, Imai Y, Yamashita T, Yasuda S, Nasu S and Van Cauteren M: Diffusion weighted whole body imaging with background body signal suppression (DWIBS): Technical improvement using free breathing, STIR and high resolution 3D display. *Radiat Med* 22: 275-282, 2004.
- Nasu K, Kuroki Y, Nawano S, Kuroki S, Tsukamoto T, Yamamoto S, Motoori K and Ueda T: Hepatic metastases: Diffusion-weighted sensitivity-encoding versus SPIO-enhanced MR imaging. *Radiology* 239: 122-130, 2006.
- Hori M, Fukunaga I, Masutani Y, Taoka T, Kamagata K, Suzuki Y and Aoki S: Visualizing non-Gaussian diffusion: Clinical application of q-space imaging and diffusional kurtosis imaging of the brain and spine. *Magn Reson Med* 11: 221-33, 2012.
- Jensen JH, Helpert JA, Ramani A, Lu H and Kaczynski K: Diffusional kurtosis imaging: The quantification of non-gaussian water diffusion by means of magnetic resonance imaging. *Magn Reson Med* 53: 1432-1440, 2005.
- Jensen JH and Helpert JA: MRI Quantification of non-Gaussian water diffusion by kurtosis analysis. *NMR Biomed* 23: 698-710, 2010.
- Jensen JH, Falangola MF, Hu C, Tabesh A, Rapalino O, Lo C and Helpert JA: Preliminary observations of increased diffusional kurtosis in human brain following recent cerebral infarction. *NMR Biomed* 24: 452-457, 2011.
- Taoka T, Fujioka M, Sakamoto M, Miyasaka T, Akashi T, Ochi T, Hori S, Uchikoshi M, Xu J and Kichikawa K: Time course of axial and radial diffusion kurtosis of white matter infarctions: Period of pseudonormalization. *Am J Neuroradiol* 35: 1509-1514, 2014.
- Raab P, Hattungen E, Franz K, Zanella FE and Lanfermann H: Cerebral gliomas: Diffusional kurtosis imaging analysis of microstructural differences. *Radiology* 254: 876-881, 2010.
- Van Cauter S, Veraart J, Sijbers J, Peeters RR, Himmelreich U, De Keyser F, Van Gool SW, Van Calenbergh F, De Vleeschouwer S, Van Hecke W and Sunaert S: Gliomas: Diffusion kurtosis MR imaging in grading. *Radiology* 263: 492-501, 2012.
- Gong NJ, Wong CS, Chan CC, Leung LM and Chu YC: Correlations between microstructural alterations and severity of cognitive deficiency in Alzheimer's disease and mild cognitive impairment: A diffusional kurtosis imaging study. *Magn Reson Imaging* 31: 688-694, 2013.
- Wang JJ, Lin WY, Lu CS, Weng YH, Ng SH, Wang CH, Liu HL, Hsieh RH, Wan YL and Wai YY: Parkinson disease: Diagnostic utility of diffusion kurtosis imaging. *Radiology* 261: 210-217, 2011.
- Kamagata K, Tomiyama H, Motoi Y, Kano M, Abe O, Ito K, Shimoji K, Suzuki M, Hori M, Nakanishi A, *et al.*: Diffusional kurtosis imaging of cingulate fibers in Parkinson disease: Comparison with conventional diffusion tensor imaging. *Magn Reson Imaging* 31: 1501-1506, 2013.
- Kamagata K, Tomiyama H, Hatano T, Motoi Y, Abe O, Shimoji K, Kamiya K, Suzuki M, Hori M, Yoshida M, *et al.*: A preliminary diffusional kurtosis imaging study of Parkinson disease: Comparison with conventional diffusion tensor imaging. *Neuroradiology* 56: 251-258, 2014.
- Adisetiyo V, Tabesh A, Di Martino A, Falangola MF, Castellanos FX, Jensen JH and Helpert JA: Attention-deficit/hyperactivity disorder without comorbidity is associated with distinct atypical patterns of cerebral microstructural development. *Hum Brain Mapp* 35: 2148-2162, 2014.
- Yoshida M, Hori M, Yokoyama K, Fukunaga I, Suzuki M, Kamagata K, Shimoji K, Nakanishi A, Hattori N, Masutani Y and Aoki S: Diffusional kurtosis imaging of normal-appearing white matter in multiple sclerosis: Preliminary clinical experience. *Jpn J Radiol* 31: 50-55, 2013.
- Gao Y, Zhang Y, Wong CS, Wu PM, Zhang Z, Gao J, Qiu D and Huang B: Diffusion abnormalities in temporal lobes of children with temporal lobe epilepsy: A preliminary diffusional kurtosis imaging study and comparison with diffusion tensor imaging. *NMR Biomed* 25: 1369-1377, 2012.
- Grossman EJ, Jensen JH, Babb JS, Chen Q, Tabesh A, Fieremans E, Xia D, Ingles M and Grossman RI: Cognitive impairment in mild traumatic brain injury: A longitudinal diffusional kurtosis and perfusion imaging study. *Am J Neuroradiol* 34: 951-957, 2013.
- Raz E, Bester M, Sigmund EE, Tabesh A, Babb JS, Jaggi H, Helpert J, Mitnick RJ and Ingles M: A better characterization of spinal cord damage in multiple sclerosis: A diffusional kurtosis imaging study. *AJNR Am J Neuroradiol* 34: 1846-1852, 2013.
- Hori M, Tsutsumi S, Yasumoto Y, Ito M, Suzuki M, Tanaka FS, Kyogoku S, Nakamura M, Tabuchi T, Fukunaga I, *et al.*: Cervical spondylosis: Evaluation of microstructural changes in spinal cord white matter and gray matter by diffusional kurtosis imaging. *Magn Reson Imaging* 32: 428-432, 2014.
- Yoshimura Y, Kuroda M, Sugianto I, Bamgbose BO, Miyahara K, Ohmura Y, Kurozumi A, Matsushita T, Ohno S, Kanazawa S and Asami J: The usefulness of Readout-segmented echo-planar imaging (RESOLVE) for bio-phantom imaging using 3-tesla clinical MRI. *Acta Med Okayama* 72: 53-59, 2018.
- Katashima K, Kuroda M, Ashida M, Sasaki T, Taguchi T, Matsuzaki H, Murakami J, Yanagi Y, Hisatomi M, Hara M, *et al.*: In vitro assessment of factors affecting the apparent diffusion coefficient of Jurkat cells using bio-phantoms. *Acta Med Okayama* 67: 359-367, 2013.
- Schneider CA, Rasband WS and Eliceiri KW: NIH image to ImageJ: 25 years of image analysis. *Nat Methods* 9: 671-675, 2012.

24. Tabesh A, Jensen JH, Ardekani BA and Helpert JA: Estimation of tensors and tensor-derived measures in diffusional kurtosis imaging. *Magn Reson Med* 65: 823-836, 2011.
25. Stehling MK, Turner R and Mansfield P: Echo-planar imaging: Magnetic resonance imaging in a fraction of a second. *Science* 254: 43-50, 1991.
26. Porter DA and Heidemann RM: High resolution diffusion-weighted imaging using readout-segmented echo-planar imaging, parallel imaging and a two-dimensional navigator-based reacquisition. *Magn Reson Med* 62: 468-475, 2009.
27. Hempel JM, Schittenhelm J, Bisdas S, Brendle C, Bender B, Bier G, Skardelly M, Tabatabai G, Castaneda Vega S, Ernemann U and Klose U: In vivo assessment of tumor heterogeneity in WHO 2016 glioma grades using diffusion kurtosis imaging: Diagnostic performance and improvement of feasibility in routine clinical practice. *J Neuroradiol* 45: 32-40, 2018.
28. Qi C, Yang S, Meng L, Chen H, Li Z, Wang S, Jiang T and Li S: Evaluation of cerebral glioma using 3T diffusion kurtosis tensor imaging and the relationship between diffusion kurtosis metrics and tumor cellularity. *J Int Med Res* 45: 1347-1358, 2017.
29. Wu R, Suo ST, Wu LM, Yao QY, Gong HX and Xu JR: Assessment of chemotherapy response in non-Hodgkin lymphoma involving the neck utilizing diffusion kurtosis imaging: A preliminary study. *Diagn Interv Radiol* 23: 245-249, 2017.
30. Wang F, Jin D, Hua XL, Zhao ZZ, Wu LM, Chen WB, Wu GY, Chen XX and Chen HG: Investigation of diffusion kurtosis imaging for discriminating tumors from inflammatory lesions after treatment for bladder cancer. *J Magn Reson Imaging* 48: 259-265, 2018.
31. Barrett T, McLean M, Priest AN, Lawrence EM, Patterson AJ, Koo BC, Patterson I, Warren AY, Doble A, Gnanaprasam VJ, *et al*: Diagnostic evaluation of magnetization transfer and diffusion kurtosis imaging for prostate cancer detection in a re-biopsy population. *Eur Radiol* 28: 3141-3150, 2018.
32. Hales TC: A proof of the Kepler conjecture. *Ann Math* 162: 1065-1185, 2005.
33. Einstein A: *Investigations on the Theory of the Brownian Movement*. Fürth R (ed). Dover Publ. Inc., New York, NY, pp81, 1956.

Development of a novel method for visualizing restricted diffusion using subtraction of apparent diffusion coefficient values

ORIGINALITY REPORT

17%

SIMILARITY INDEX

10%

INTERNET SOURCES

13%

PUBLICATIONS

8%

STUDENT PAPERS

PRIMARY SOURCES

1	spandidos-publications.com Internet Source	2%
2	eprints.lib.okayama-u.ac.jp Internet Source	1%
3	Nilsson, Markus, Danielle Westen, Freddy Ståhlberg, Pia C. Sundgren, and Jimmy Lätt. "The role of tissue microstructure and water exchange in biophysical modelling of diffusion in white matter", Magnetic Resonance Materials in Physics Biology and Medicine, 2013. Publication	1%
4	jhoonline.biomedcentral.com Internet Source	1%
5	www.researchsquare.com Internet Source	1%
6	Kuroda, . "In vitro experimental study of the relationship between the apparent diffusion	1%

coefficient and changes in cellularity and cell morphology", *Oncology Reports*, 2009.

Publication

7	Submitted to Arizona State University Student Paper	1 %
8	Submitted to Pennsylvania State System of Higher Education Student Paper	1 %
9	sdsjournal.com Internet Source	1 %
10	"Glioma Imaging", Springer Science and Business Media LLC, 2020 Publication	<1 %
11	IFMBE Proceedings, 2013. Publication	<1 %
12	Submitted to Rochester Institute of Technology Student Paper	<1 %
13	Weiliang Qian, Qian Chen, Zhongshuai Zhang, Hong Wang, Jibin Zhang, Jianming XU. "Comparison between readout-segmented and single-shot echo-planar imaging in the evaluation of cervical cancer staging", <i>The British Journal of Radiology</i> , 2018 Publication	<1 %
14	onlinelibrary.wiley.com Internet Source	<1 %

15	shizuoka.repo.nii.ac.jp Internet Source	<1 %
16	www.kokuhoken.or.jp Internet Source	<1 %
17	Submitted to UNITEC Institute of Technology Student Paper	<1 %
18	Shi, Jingjing, Liwen Chang, Jian Wang, Shun Zhang, Yihao Yao, Shuixia Zhang, Rifeng Jiang, Linying Guo, Hanxiong Guan, and Wenzhen Zhu. "Initial Application of Diffusional Kurtosis Imaging in Evaluating Brain Development of Healthy Preterm Infants", PLoS ONE, 2016. Publication	<1 %
19	"ECR 2018 - BOOK OF ABSTRACTS", Insights into Imaging, 2018 Publication	<1 %
20	www.health.harvard.edu Internet Source	<1 %
21	www.oncotarget.com Internet Source	<1 %
22	Hans. J. Laubach. "A Phantom for diffusion-weighted imaging of acute stroke", Journal of Magnetic Resonance Imaging, 11/1998 Publication	<1 %
23	Ke Wang, Jingyun Cheng, Yan Wang, Guangyao Wu. "Renal cell carcinoma:	<1 %

preoperative evaluate the grade of histological malignancy using volumetric histogram analysis derived from magnetic resonance diffusion kurtosis imaging", Quantitative Imaging in Medicine and Surgery, 2019

Publication

24

Klaus Seppi, Michael F.H. Schocke, Katherina J. Mair, Regina Esterhammer et al. "Diffusion-weighted imaging in Huntington's disease", Movement Disorders, 2006

<1 %

25

M. Matsuki, Y. Inada, G. Nakai, F. Tatsugami, M. Tanikake, I. Narabayashi, D. Masuda, Y. Arisaka, K. Takaori, N. Tanigawa. "Diffusion-weighted MR imaging of pancreatic carcinoma", Abdominal Imaging, 2007

<1 %

26

Submitted to Medizinischen Universität Wien

Student Paper

<1 %

27

Submitted to Queen Mary and Westfield College

Student Paper

<1 %

28

Taro Takahara, Thomas C. Kwee. "Chapter 14 Diffusion-Weighted Whole-Body Imaging with Background Body Signal Suppression (DWIBS)", Springer Science and Business Media LLC, 2010

<1 %

29

epdf.tips

Internet Source

<1 %

30

radiology.rsna.org

Internet Source

<1 %

31

"ECR 2019: Book of Abstracts", Insights into Imaging, 2019

Publication

<1 %

32

Submitted to Anglia Ruskin University

Student Paper

<1 %

33

Anna Q. Cai, Kerry A. Landman, Barry D. Hughes. "Multi-scale modeling of a wound-healing cell migration assay", Journal of Theoretical Biology, 2007

Publication

<1 %

34

Phillips, Jonathan, and Geoffrey D Charles-Edwards. "A simple and robust test object for the assessment of isotropic diffusion kurtosis : The Assessment of Isotropic Diffusion Kurtosis", Magnetic Resonance in Medicine, 2014.

Publication

<1 %

35

Submitted to University of Hong Kong

Student Paper

<1 %

36

Yoram Cohen, Debbie Anaby, Darya Morozov. "Diffusion MRI of the spinal cord: from

<1 %

structural studies to pathology", NMR in
Biomedicine, 2017

Publication

37

link.springer.com

Internet Source

<1 %

38

lup.lub.lu.se

Internet Source

<1 %

39

mriquestions.com

Internet Source

<1 %

40

publicatio.bibl.u-szeged.hu

Internet Source

<1 %

41

www.birpublications.org

Internet Source

<1 %

42

"Encyclopedia of Clinical Neuropsychology",
Springer Science and Business Media LLC,
2018

Publication

<1 %

43

Submitted to University of Alabama at
Birmingham

Student Paper

<1 %

44

Zhang, Shun, Yihao Yao, Jingjing Shi, Xiangyu
Tang, Lingyun Zhao, and Wenzhen Zhu. "The
temporal evolution of diffusional kurtosis
imaging in an experimental middle cerebral
artery occlusion (MCAO) model", Magnetic
Resonance Imaging, 2016.

Publication

<1 %

Exclude quotes On

Exclude matches < 5 words

Exclude bibliography On